

CASE REPORT

Nagoya J. Med. Sci. 85. 195-203, 2023 doi:10.18999/nagjms.85.1.195

# Myelodysplastic syndrome with trisomy 8 presenting periodic fever and multiple MEFV gene variants outside exon 10: a case report

Noriyuki Takahashi<sup>1,2</sup>, Ryo Hanajiri<sup>3</sup>, Masashi Suzuki<sup>4</sup>, Chise Anan<sup>5</sup>, Atsushi Inagaki<sup>6,7</sup>, Dai Kishida<sup>8</sup>, Shohei Ozawa<sup>2</sup>, Sho Kohri<sup>2</sup>, Nobuhide Kamiya<sup>9</sup>, Motoki Sato<sup>2</sup> and Juichi Sato<sup>2</sup>

<sup>1</sup>Department of Education for Community-Oriented Medicine, Nagoya University Graduate School of Medicine, Nagoya, Japan

<sup>2</sup>Department of General Medicine, Nagoya University Hospital, Nagoya, Japan

<sup>3</sup>Department of Hematology and Oncology, Nagoya University Graduate School of Medicine, Nagoya, Japan <sup>4</sup>Department of Neurology, Nagoya University Graduate School of Medicine, Nagoya, Japan <sup>5</sup>Department of Neurology, NTT West Tokai Hospital, Nagoya, Japan <sup>6</sup>Department of Hematology and Oncology, Nagoya City University West Medical Center, Nagoya, Japan <sup>7</sup>Department of Hematology and Oncology, Nagoya City University Graduate School of Medical Sciences, Nagoya, Japan

<sup>8</sup>Department of Medicine (Neurology and Rheumatology), Shinshu University School of Medicine,

Matsumoto, Japan <sup>9</sup>Department of General Medicine, Meitoh Hospital, Nagoya, Japan

#### ABSTRACT

Myelodysplastic syndrome is associated with the development of autoinflammatory conditions, such as recurrent fever, polymyalgia, arthralgia, and erythema. Trisomy 8 is a common chromosomal abnormality in patients with myelodysplastic syndrome. Myelodysplastic syndrome with trisomy 8 involves autoinflammatory conditions, especially Behçet's disease-like symptoms with intestinal mucosal damage. MEFV variants, particularly those in exon 10, are pathogenic in familial Mediterranean fever, the most common autoinflammatory disease, presenting typical symptoms such as periodic fever and pleuritis/pericarditis/ peritonitis. MEFV variants outside exon 10 are common in Japanese patients with familial Mediterranean fever and are associated with atypical symptoms, including myalgia and erythema. MEFV variants in myelodysplastic syndrome with trisomy 8 have rarely been investigated, although myelodysplastic syndrome with trisomy 8 might develop autoinflammatory conditions similar to those in familial Mediterranean fever. We encountered a 67-year-old man who had myelodysplastic syndrome with trisomy 8 and multiple MEFV variants outside exon 10. He presented with periodic fever, as well as chest/abdominal pain, myalgia, and erythema, although the symptoms did not fulfill the diagnostic criteria of familial Mediterranean fever. We discussed the possibility that these symptoms are modified by MEFV variants outside exon 10 in myelodysplastic syndrome with trisomy 8.

Keywords: autoinflammatory disease, myelodysplastic syndrome, trisomy 8, MEFV gene

Abbreviations: FMF: familial Mediterranean fever

Medicine, 65 Tsurumai-cho, Showa-ku, Nagoya 466-8550, Japan

Tel: +81-52-744-2031, E-mail: nori1007@med.nagoya-u.ac.jp

Received: November 1, 2021; accepted: March 23, 2022

Corresponding Author: Noriyuki Takahashi, MD, PhD

Department of Education for Community-Oriented Medicine, Nagoya University Graduate School of

#### Noriyuki Takahashi et al

MDS: myelodysplastic syndrome

NF-KB: nuclear factor k-light-chain-enhancer of activated B cells

This is an Open Access article distributed under the Creative Commons Attribution-NonCommercial-NoDerivatives 4.0 International License. To view the details of this license, please visit (http://creativecommons.org/licenses/by-nc-nd/4.0/).

#### **INTRODUCTION**

Studies have shown that cellular genetic abnormalities (eg, chromosomal abnormalities and somatic variants) in patients with myelodysplastic syndrome (MDS) are associated with autoinflammatory disease.<sup>1,2</sup> Autoinflammatory disease is characterized by the dysregulation of innate immunity, in which myeloid lineage cells (ie, neutrophils) and monocyte lineage cells (ie, macrophages) are important cellular players.<sup>1,2</sup> The discovery of a novel adult-onset autoinflammatory disease associated with MDS has indicated the importance of characterizing the autoinflammatory disease in MDS cases.<sup>2,3</sup> Among 134 patients with MDS, 61 (46.3%) had an autoinflammatory condition, including recurrent fever, polymyalgia, arthralgia, arthritis, erythema, and pleural effusion.<sup>1</sup> Trisomy 8 is a common chromosomal abnormality in patients with MDS, occurring in approximately 10% of cases.<sup>4</sup> Trisomy 8 in patients with MDS causes autoinflammatory conditions, especially Behçet's disease-like symptoms (eg, fever, abdominal pain, and ulcerative intestinal lesions).<sup>5.9</sup> Only a few other inflammatory conditions are related to MDS trisomy 8: pyoderma gangrenosum, Sweet's syndrome, pulmonary alveolar proteinosis, and inflammatory arthritis.<sup>10</sup> Although some reports have suggested that trisomy 8 in patients with MDS leads to periodic fever and erythema nodosum without intestinal mucosal damage, these cases are currently recognized as being within the category of Behcet's disease-like symptoms.<sup>8,9</sup>

Gain-of-function variants in pyrin, a product of the MEFV gene, cause familial Mediterranean fever (FMF).<sup>11</sup> FMF is the most common autoinflammatory disease, affecting 120,000 people worldwide.<sup>11</sup> The Tel-Hashomer criteria described by Livneh et al are widely used to diagnose FMF.<sup>12</sup> They include five major criteria and four minor criteria. The five major criteria are: 1) peritonitis; 2) pleuritis or pericarditis; 3) monoarthritis; 4) fever alone; and 5) incomplete abdominal attacks differing from the typical attacks. The four minor criteria are: 1) and 2) incomplete attacks differing from the typical attacks, involving the chest or joints, respectively; 3) exertional leg pain; and 4) favorable response to colchicine. To diagnose FMF, one or more major criteria or two or more minor criteria should be met. Typical symptoms of FMF, including pleuritis and peritonitis, are related to variants in exon 10 of the MEFV gene.<sup>13,14</sup> Conversely, other MEFV variants (outside exon 10), which are more common in Japanese individuals, produce atypical symptoms, including myalgia and erythema.<sup>13-15</sup> Tanaka et al reported a patient with MDS who had trisomy 8 and an MEFV variant (outside exon 10) that manifested as periodic fevers and intestinal Behçet's disease-like symptoms.<sup>16</sup> However, to the best of our knowledge, no reports have been published describing MDS trisomy 8 presenting with periodic fever involving multiple MEFV variants (outside exon 10) with a suspicion of autoinflammatory conditions other than Behcet's disease-like symptoms. Here, we describe a patient with MDS and trisomy 8 exhibiting multiple MEFV variants outside exon 10, although his symptoms such as periodic fever, as well as chest/abdominal pain, myalgia, and erythema, did not fulfill the diagnostic criteria of FMF.

## CASE PRESENTATION

Our patient, a 67-year-old Japanese man with no family history of periodic fever, presented to our hospital. At the age of 61 years, he had begun to experience fever "attacks" of 40°C at

intervals of approximately 4 weeks; the duration of each attack was approximately 5–7 days. Symptoms were right anterior chest pain, left posterior back pain, abdominal pain, upper- and lower-extremity myalgia, and bilateral leg erythema. He did not experience oral aphtha/uveitis/ genital ulcers. During each fever attack, thrombocytopenia and macrocytic anemia appeared (platelets  $13.5 \times 10^4/\mu$ L; hemoglobin 7.7 g/dL at admission), along with an elevated inflammatory response (C-reactive protein of 22.34 mg/dL at admission); however, his symptoms consistently resolved spontaneously (Table 1). Bone marrow examination revealed orthomorphic to partially

Laboratory data	a on admission				
Complete blood count		Biochemistry		Immunologic test (continues)	
WBC	7700/µL	Total protein	7.9 g/dL	IgG	1,833 mg/dL
Neutrophils	78.5%	Albumin	3.3 g/dL	IgA	287 mg/dL
Lymphocytes	14.4%	Glucose	118 mg/dL	IgM	98 mg/dL
Atypical	1.0%	BUN	40.9 mg/dL	Genetic analysis	
lymphocytes		Creatinine	1.54 mg/dL	Chromosomal	47, XY, +8 [18 cells/
Blasts	0%	Na	134 mEq/L	analysis	
RBC	208×104/µL	Κ	3.9 mEq/L	(G-band) WT1 mRNA HLA	20 cells]
Hemoglobin	7.7 g/dL	Cl	94 mEq/L		170 copy/μg RNA
Hematocrit	23.9%	AST	33 U/L		A24, B7, B52,
MCV	114.9 fL	ALT	16 U/L	112/1	DR1, DR15
Platelets	13.5×10 <sup>4</sup> /µL	_ LDH	362 U/L	MEFV gene	E148Q (exon 2), heterozygous
Coagulation		_ γ-GTP	20 U/L	WILL' V gene	
PT-INR	1.01	CK	516 U/L		R202Q (exon 2), heterozygous
APTT	30.3 seconds	CRP	22.34 mg/dL		
Fibrinogen	637 mg/dL	Ferritin	2,318 ng/mL		\$503C (exon 5),
D-dimer	0.67 µg/mL	_ Vitamin B12	776 pg/mL		heterozygous
Endocrine		_ Folic acid	10.0 ng/mL	Serum cytokine (febrile)	
TSH	1.6078 µU/mL	sIL-2R	842.0 U/mL	TNF- $\alpha$ 3.4	3.46 pg/mL
Free T3	2.03 pg/mL	MMP-3	89.8 ng/mL		(NR 0.75–1.66
Free T4	1.57 ng/dL	_ HTLV-1 Ab	0.1 C.O.I		pg/mL)
Urine Immunologic test			est	IL-1β 194 pg/mL	
U-glucose	(-)	Anti-Tg Ab	22.4 IU/mL	-	(NR <10 pg/mL)
U-protein	(-)	Anti-TPO Ab	33 IU/mL	IL-6	35.5 pg/mL
U-occult blood	(-)	ANA	<×40		(NR <4.0 pg/mL)
		PR3-ANCA	<1.0 U/mL	IL-18	720 pg/mL
		MPO-ANCA	<1.0 U/mL		(No suggested NR)

Table 1 Laboratory data upon hospital admission and serum cytokine analysis in a febrile period

ALT: alanine aminotransferase

ANA: anti-nucleolar antigen

Anti-Tg Ab: anti-thyroglobulin antibody

Anti-TPO Ab: anti-thyroid peroxidase antibody

APTT: activated partial thromboplastin time

AST: aspartate aminotransferase

BUN: blood urea nitrogen

#### Noriyuki Takahashi et al

CK: creatine kinase Cl: chlorine CRP: C-reactive protein γ-GTP: γ-glutamyl transpeptidase HLA: human leukocyte antigen HTLV-1 Ab: human T-lymphotropic virus type 1 antibody Ig: immunoglobulin IL: interleukin K: potassium LDH: lactate dehydrogenase MCV: mean corpuscular volume MMP-3: matrix metalloprotease 3 MPO-ANCA: myeloperoxidase anti-neutrophil cytoplasmic antibodies Na: sodium NR: normal range PR3-ANCA: proteinase 3 anti-neutrophil cytoplasmic antibodies PT-INR: prothrombin time-international normalized ratio RBC: red blood cell sIL-2R: serum interleukin-2 receptor TNF- $\alpha$ : tumor necrosis factor- $\alpha$ TSH: thyroid-stimulating hormone WBC: white blood cell WT1 mRNA: Wilms' tumor 1 gene mRNA

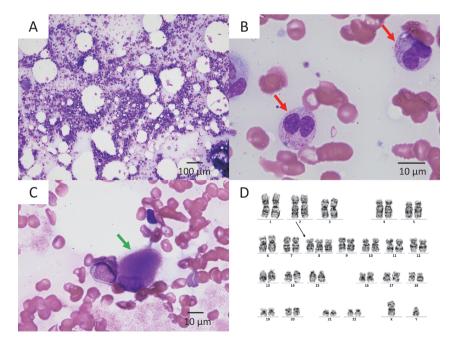

Fig. 1 Bone marrow smear images

Low-power field shows orthomorphic to partially hyperplastic bone marrow with increased megakaryocytes (Panel A; scale bar =  $100 \ \mu m$ ). High-power fields show specific morphological abnormalities indicative of myelodysplastic syndrome with hypo-segmented mature neutrophils (red arrows) (Panel B; scale bar =  $10 \ \mu m$ ) and micro-megakaryocytes (green arrow) (Panel C; scale bar =  $10 \ \mu m$ ). Panels A–C depict Giemsa staining results. Black arrows indicate trisomy 8 (Panel D).

hyperplastic bone marrow with increased megakaryocytes and specific morphological abnormalities with hypo-segmented mature neutrophils and micro-megakaryocytes. Chromosomal analysis (G-band) revealed 47,XY,+8 in 18/20 cells. The patient was thus diagnosed with MDS-refractory cytopenia with multi-lineage dysplasia (ie, MDS-RCMD) and trisomy 8 (Fig. 1). Two sets of blood cultures were negative. Contrast-enhanced computed tomography and gallium-67 citrate scintigraphy showed no obvious findings regarding the origin of the fever. Upper and lower gastrointestinal endoscopy showed no malignant findings/ulcerative lesions. Enteroscopy was not performed because bloody/black stools never appeared. Skin biopsies of erythema and purpura on both legs showed no obvious vasculitis/neutrophilic infiltration. The patient exhibited gait disturbance as well as dysarthria, which became worse. The patient's general condition improved during afebrile periods, although neurological symptoms, including impaired gait and dysarthria, remained. There was muscle weakness in distal muscles but not in proximal muscles (eg, deltoid, iliopsoas, and quadriceps). Needle electromyography showed no obvious myogenic findings; there were no fibrillation potentials, positive sharp waves, or myogenic changes of motor unit potentials in proximal muscles (tested in deltoid, biceps, and quadriceps). Elevated creatinine kinase at admission was normalized without specific therapy. Head magnetic resonance imaging showed chronic cerebral ischemic changes, and spine magnetic resonance imaging showed osteoarthritis, as well as cervical and lumbar spinal canal stenosis (C3/4-6/7, L3/4, L4/5). The patient did not exhibit findings suggestive of meningitis on cerebrospinal fluid examination.

At the time of determining the therapeutic plan, no evidence suggested the cause of the periodic fever, such as bacterial infection, solid malignancy, myositis, meningitis, vasculitis, Sweet's syndrome, Behçet's disease, or tumor necrosis factor receptor-associated periodic syndrome (ie, TRAPS), except for MDS with trisomy 8. The symptoms of periodic fever, chest/abdominal/left

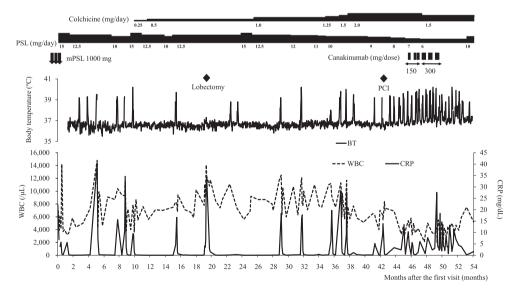

Fig. 2 Clinical course of this patient

BT: body temperature CRP: C-reactive protein mPSL: methylprednisolone PCI: percutaneous coronary intervention PSL: prednisolone WBC: white blood cell posterior back pain, upper- and lower-extremity myalgia, and bilateral leg erythema resembled FMF. We investigated only all 10 exons of the *MEFV* gene in the affected patient, based on reports of known variants according to the Infevers database (http://fmf.igh.cnrs.fr/ISSAID/infevers/).<sup>17</sup> These investigations revealed the heterozygotic variants E148Q (exon 2), R202Q (exon 2), and S503C (exon 5) in the *MEFV* gene.

The patient began 15 mg of prednisolone daily followed by pulse treatment (1 g of methylprednisolone per day for 3 consecutive days) considering the inflammatory condition in relation to MDS with trisomy 8, but his periodic fever did not disappear (Fig. 2). Then, we considered the possibility that the symptoms were related to FMF. Colchicine was initiated and corticosteroid treatment was gradually reduced, but the interval between the fever attacks shortened to approximately once every 2 weeks. Canakinumab treatment did not help to resolve the fever attacks and was therefore discontinued after 4 months. Currently, the patient continues to experience periodic fever at intervals of 1–3 months, despite the oral administration of 10 mg of prednisolone daily. The patient underwent lung lobectomy of the upper right lobe for adenocarcinoma and percutaneous coronary intervention for acute myocardial infarction during the follow-up period (at 19 and 42 months after the first visit to our hospital, respectively).

#### DISCUSSION

Our patient exhibited MDS with trisomy 8 and periodic fever complicated by chest/abdominal pain, myalgia, and erythema, although there were no specific findings, including pleuritis, peritonitis, arthritis, and vasculitis. Our patient was diagnosed with MDS-refractory cytopenia with multi-lineage dysplasia at the time of diagnosis in accordance with the 2008 World Health Organization criteria.<sup>18</sup> The symptoms of our patient resembled FMF, despite not fulfilling the criteria for this condition. Our patient exhibited typical FMF symptoms such as chest pain and exertional leg pain, which are compatible with the Tel-Hashomer criteria. However, a period of 5–7 febrile days was longer than that of typical attacks (lasting between 12 hours and 3 days in the criteria), and he did not exhibit typical FMF findings (eg, pleuritis, peritonitis, and monoarthritis) during periods of fever. Furthermore, a reduction in the frequency of fever attacks was finally achieved not by colchicine, but by corticosteroid. The Tel-Hashomer criteria do not strictly define a good response to colchicine, but the administration of this treatment is expected to reduce fever attack frequency and symptom severity.<sup>11,12</sup>

The patient had multiple *MEFV* variants in exons 2 and 5. *MEFV* variants have been associated with diseases other than FMF, such as vasculitis including IgA vasculitis, polyarteritis nodosa, Behçet's disease, and juvenile rheumatoid arthritis, although the exon sites were not reported.<sup>19-21</sup> *MEFV* variants in MDS were previously reported in Sweet's disease and patients with intestinal Behçet's disease-like symptoms.<sup>16,22</sup> These diseases were potential differential diagnoses of our patient. Although small bowel inflammation was not completely ruled out, none of these diseases sufficiently explained the periodic fever condition and clinical findings of the patient.

MDS, trisomy 8, and multiple *MEFV* gene variants can be etiologically associated with the activation of innate immunity. Nuclear factor kappa-light-chain-enhancer of activated B cells (NF- $\kappa$ B) is an important component of the innate immune response, and is also important in the pathogenesis of autoinflammation.<sup>23,24</sup> In MDS, the pathway through Toll-like receptors (TLRs), which activate NF- $\kappa$ B, is overactive.<sup>25</sup> Trisomy 8 has the possibility of being involved in the activation of NF- $\kappa$ B. A report suggests that trisomy 8 causes duplication of the IkB kinase  $\beta$  gene.<sup>26</sup> IkB kinase  $\beta$  is a protein that promotes apoptosis-resistant, proinflammatory, and proliferative pathways through NF- $\kappa$ B.<sup>23,27</sup> Pyrin, encoded by the *MEFV* gene, binds to and

deregulates IkB $\alpha$ , which originally functions to inactivate the NF- $\kappa$ B pathway, and results in the activation of NF- $\kappa$ B.<sup>23,28</sup>

The pathogenic significance of each *MEFV* variant in patients who have MDS with trisomy 8 is unclear because *MEFV* variants in MDS with trisomy 8 are rarely investigated in affected patients. Among the *MEFV* variants in FMF, E148Q and R202Q in exon 2 and S503C in exon 5 are assumed to have unknown or no pathogenicity.<sup>29,30</sup> However, E148Q in exon 2, in combination with non-exon 10 variants, may cause clinical manifestations of FMF (eg, periodic fevers, abdominal pain, and arthralgia).<sup>31</sup> The coexistence of E148Q and R202Q variants in exon 2 was also reported as a disease modifier in chronic myelogenous leukemia-associated Sweet's disease.<sup>32</sup> Multiple reports have suggested a pathogenic role for S503C in exon 5.<sup>33-35</sup> Therefore, although it is still controversial whether *MEFV* variants are involved in its pathogenesis, they may have a disease-modifying effect on the autoinflammatory pathology of MDS with trisomy 8.

This case report had several limitations. First, it was not determined whether the *MEFV* variants that occurred in this patient were germinal or somatic. In FMF, *MEFV* gene variants occur in the germline.<sup>2,11</sup> Therefore, it is natural that the patient was born with multiple *MEFV* variants but was asymptomatic and developed MDS trisomy 8 later in life. Conversely, Watad et al reported that somatic variants in MDS are a risk factor for autoinflammatory diseases.<sup>1</sup> A report also suggests that acquired *MEFV* variants occurred in patients with polycythemia myelofibrosis.<sup>36</sup> Thus, it is notable that the *MEFV* variants were caused by MDS along with trisomy 8 in our reported case. Second, the cause of our patient's neurological symptoms, which occur in approximately 14% of autoinflammatory diseases associated with MDS.<sup>1</sup> Because our patient exhibited thyroid autoantibodies, his neurological symptoms may also have been related to an autoimmune mechanism associated with MDS.<sup>37</sup> Furthermore, his chronic cerebral ischemia, as well as his cervical and lumbar spinal canal stenosis, may have led to a worse overall condition during periods of fever.

#### CONCLUSION

We encountered a patient who had MDS with trisomy 8 and exhibited multiple *MEFV* variants outside exon 10. However, the symptoms of the patient did not fulfill the Tel-Hashomer criteria for diagnosing FMF. The findings in this case suggest that MDS with trisomy 8 may be complicated by *MEFV* variants, which are related to the autoinflammatory pathogenesis.

#### **ACKNOWLEDGEMENTS**

We thank Ryan Chastain-Gross, PhD, and J. Ludovic Croxford, PhD, from Edanz (https://jp.edanz.com/ac) for editing drafts of this manuscript.

## ETHICAL STATEMENT

This case report was approved by the university ethics review committee (approval number: 2018-0445), of which the first author was a former member. Written informed consent was obtained from the patient for the publication of this report.

#### CONFLICTS OF INTEREST STATEMENT

NT reports that his current affiliated institution was established by donations from Aichi Prefecture and Nagoya City, Japan, and that he has received grants and personal fees from Novartis Pharma KK outside the submitted work.

## FUNDING STATEMENT

Nothing to disclose.

#### REFERENCES

- 1 Watad A, Kacar M, Bragazzi NL, et al. Somatic mutations and the risk of undifferentiated autoinflammatory disease in MDS: an under-recognized but prognostically important complication. *Front Immunol.* 2021;12:610019. doi:10.3389/fimmu.2021.610019.
- 2 Oganesyan A, Hakobyan Y, Terrier B, Georgin-Lavialle S, Mekinian A. Looking beyond VEXAS: coexistence of undifferentiated systemic autoinflammatory disease and myelodysplastic syndrome. *Semin Hematol.* 2021;58(4):247–253. doi:10.1053/j.seminhematol.2021.10.003.
- 3 Beck DB, Ferrada MA, Sikora KA, et al. Somatic mutations in *UBA1* and severe adult-onset autoinflammatory disease. *N Engl J Med.* 2020;383(27):2628–2638. doi:10.1056/NEJMoa2026834.
- 4 Tefferi A, Vardiman JW. Myelodysplastic syndromes. N Engl J Med. 2009;361(19):1872–1885. doi:10.1056/ NEJMra0902908.
- 5 Lin YC, Liang TH, Chang HN, Lin JS, Lin HY. Behçet disease associated with myelodysplastic syndrome. J Clin Rheumatol. 2008;14(3):169–174. doi:10.1097/RHU.0b013e3181776bde.
- 6 Shen Y, Ma HF, Luo D, Cai JF, Zou J, Guan JL. High incidence of gastrointestinal ulceration and cytogenetic aberration of trisomy 8 as typical features of Behçet's disease associated with myelodysplastic syndrome: a series of 16 consecutive Chinese patients from the Shanghai Behçet's disease database and comparison with the literature. *Biomed Res Int.* 2018;2018:8535091. doi:10.1155/2018/8535091.
- 7 Wesner N, Drevon L, Guedon A, et al. Inflammatory disorders associated with trisomy 8-myelodysplastic syndromes: French retrospective case-control study. *Eur J Haematol.* 2019;102(1):63–69. doi:10.1111/ ejh.13174.
- 8 Esatoglu SN, Hatemi G, Salihoglu A, Hatemi I, Soysal T, Celik AF. A reappraisal of the association between Behçet's disease, myelodysplastic syndrome and the presence of trisomy 8: a systematic literature review. *Clin Exp Rheumatol.* 2015;33(6 Suppl 94):S145-S151.
- 9 Fujimura T, Yukawa N, Nakashima R, et al. Periodic fever and erythema nodosum associated with MDS with trisomy 8: report of two cases and review of the literature. *Mod Rheumatol.* 2010;20(4):413–419. doi:10.1007/s10165-010-0291-9.
- 10 Jachiet V, Fenaux P, Sevoyan A, et al. Inflammatory and immune disorders associated with myelodysplastic syndromes. *Hemato*. 2021;2(2):329–346. doi:10.3390/hemato2020019.
- 11 Padeh S, Bilginer Y, Ozen S. Familial Mediterranean Fever. In: Hashkes PJ, Laxer RM, Simon A, eds. *Textbook of Autoinflammation.* Switzerland: Springer Nature; 2019:chap 16. doi:10.1007/978-3-319-98605-0.
- 12 Livneh A, Langevitz P, Zemer D, et al. Criteria for the diagnosis of familial Mediterranean fever. *Arthritis Rheum.* 1997;40(10):1879–1885. doi:10.1002/art.1780401023.
- 13 Migita K, Uehara R, Nakamura Y, et al. Familial Mediterranean fever in Japan. *Medicine (Baltimore)*. 2012;91(6):337–343. doi:10.1097/MD.0b013e318277cf75.
- 14 Migita K, Agematsu K, Yazaki M, et al. Familial Mediterranean fever: genotype-phenotype correlations in Japanese patients. *Medicine (Baltimore)*. 2014;93(3):158–164. doi:10.1097/MD.0000000000029.
- 15 Kishida D, Nakamura A, Yazaki M, Tsuchiya-Suzuki A, Matsuda M, Ikeda S. Genotype-phenotype correlation in Japanese patients with familial Mediterranean fever: differences in genotype and clinical features between Japanese and Mediterranean populations. *Arthritis Res Ther.* 2014;16(5):439. doi:10.1186/ s13075-014-0439-7.
- 16 Tanaka N, Sakuraba H, Hiraga H, et al. Long-term maintenance of the mucosal healing induced by azacitidine therapy in a patient with intestinal Behçet's-like disease accompanied with myelodysplastic syndrome involving trisomy 8. *Immunol Med.* 2019;42(3):135–141. doi:10.1080/25785826.2019.1687251.

- 17 Sarrauste de Menthière C, Terriere S, Pugnère D, Ruiz M, Demaille J, Touitou I. INFEVERS: the registry for FMF and hereditary inflammatory disorders mutations. *Nucleic Acids Res.* 2003;31(1):282–285. doi:10.1093/ nar/gkg031.
- 18 Vardiman JW, Thiele J, Arber DA, et al. The 2008 revision of the World Health Organization (WHO) classification of myeloid neoplasms and acute leukemia: rationale and important changes. *Blood*. 2009;114(5):937–951. doi:10.1182/blood-2009-03-209262.
- 19 Abbara S, Grateau G, Ducharme-Bénard S, Saadoun D, Georgin-Lavialle S. Association of vasculitis and familial Mediterranean fever. *Front Immunol.* 2019;10:763. doi:10.3389/fimmu.2019.00763.
- 20 Touitou I, Magne X, Molinari N, et al. MEFV mutations in Behçet's disease. *Hum Mutat.* 2000;16(3):271–272. doi:10.1002/1098-1004(200009)16:3<271::AID-HUMU16>3.0.CO;2-A.
- 21 Ayaz NA, Ozen S, Bilginer Y, et al. MEFV mutations in systemic onset juvenile idiopathic arthritis. *Rheumatology (Oxford).* 2009;48(1):23–25. doi:10.1093/rheumatology/ken409.
- 22 Jo T, Horio K, Migita K. Sweet's syndrome in patients with MDS and *MEFV* mutations. *N Engl J Med*. 2015;372(7):686–688. doi:10.1056/NEJMc1412998.
- 23 Alberts B, Johnson A, Lewis J, et al. Chapter 15 Cell Signaling. In: *Molecular Biology of the Cell*. Sixth ed. New York: Garland Science; 2017:813–888.
- 24 Lorente-Sorolla C, Netea MG, Ballestar E. Epigenetics in Autoinflammation. In: Hashkes PJ, Laxer RM, Simon A, eds. *Textbook of Autoinflammation*. Switzerland: Springer Nature; 2019:chap 3. doi:10.1007/978-3-319-98605-0.
- 25 Glenthøj A, Ørskov AD, Hansen JW, Hadrup SR, O'Connell C, Grønbæk K. Immune mechanisms in myelodysplastic syndrome. *Int J Mol Sci.* 2016;17(6):944. doi:10.3390/ijms17060944.
- 26 Vander Pluym JH, O'Sullivan J, Andrew G, Bolduc FV. Genomic characterization of chromosome 8 pericentric trisomy. *Clin Case Rep.* 2015;3(7):570–577. doi:10.1002/ccr3.234.
- 27 Schmid JA, Birbach A. IκB kinase β (IKKβ/IKK2/IKBKB)—A key molecule in signaling to the transcription factor NF-κB. *Cytokine Growth Factor Rev.* 2008;19(2):157–165. doi:10.1016/j.cytogfr.2008.01.006.
- 28 Chae JJ, Wood G, Richard K, et al. The familial Mediterranean fever protein, pyrin, is cleaved by caspase-1 and activates NF-κB through its N-terminal fragment. *Blood.* 2008;112(5):1794–1803. doi:10.1182/ blood-2008-01-134932.
- 29 Fujikura K. Global epidemiology of familial Mediterranean fever mutations using population exome sequences. *Mol Genet Genom Med.* 2015;3(4):272–282. doi:10.1002/mgg3.140.
- 30 Bernot A, Da Silva C, Petit JL, et al. Non-founder mutations in the *MEFV* gene establish this gene as the cause of familial Mediterranean fever (FMF). *Hum Mol Genet*. 1998;7(8):1317–1325. doi:10.1093/ hmg/7.8.1317.
- 31 Fujimoto K, Hidaka Y, Koga T, et al. *MEFV* E148Q variant is more associated with familial Mediterranean fever when combined with other non-exon 10 *MEFV* variants in Japanese patients with recurrent fever. *Mod Rheumatol.* 2021;31(6):1208–1214. doi:10.1080/14397595.2021.1880534.
- 32 Miyoshi T, Yamashita K, Ohno T, et al. Familial Mediterranean fever gene as a possible modifier of Sweet syndrome with chronic myelogenous leukemia. *Acta Haematol.* 2008;120(1):57–62. doi:10.1159/000158578.
- 33 Sugie M, Ouchi T, Kishida D, Yasaki S. Atypical type of familial Mediterranean fever: an underdiagnosed cause of chronic aseptic meningitis. *Neurol Clin Neurosci.* 2018;6(6):191–193. doi:10.1111/ncn3.12232.
- 34 Kimura K, Mizooka M, Migita K, et al. Five cases of familial Mediterranean fever in Japan: the relationship with *MEFV* mutations. *Intern Med.* 2018;57(16):2425–2429. doi:10.2169/internalmedicine.0057-17.
- 35 Sato T, Takezaki S, Goto T, et al. Atypical familial Mediterranean fever in a Japanese boy with heterozygous *MEFV* p. Ser503Cys exon 5 variant. *Case Rep Pediatr.* 2021;2021:6650226. doi:10.1155/2021/6650226.
- 36 Shinar Y, Tohami T, Livneh A, et al. Acquired familial Mediterranean fever associated with a somatic MEFV mutation in a patient with JAK2 associated post-polycythemia myelofibrosis. Orphanet J Rare Dis. 2015;10:86. doi:10.1186/s13023-015-0298-6.
- 37 Komrokji RS, Kulasekararaj A, Al Ali NH, et al. Autoimmune diseases and myelodysplastic syndromes. *Am J Hematol.* 2016;91(5):E280-E283. doi:10.1002/ajh.24333.